

FIG 1

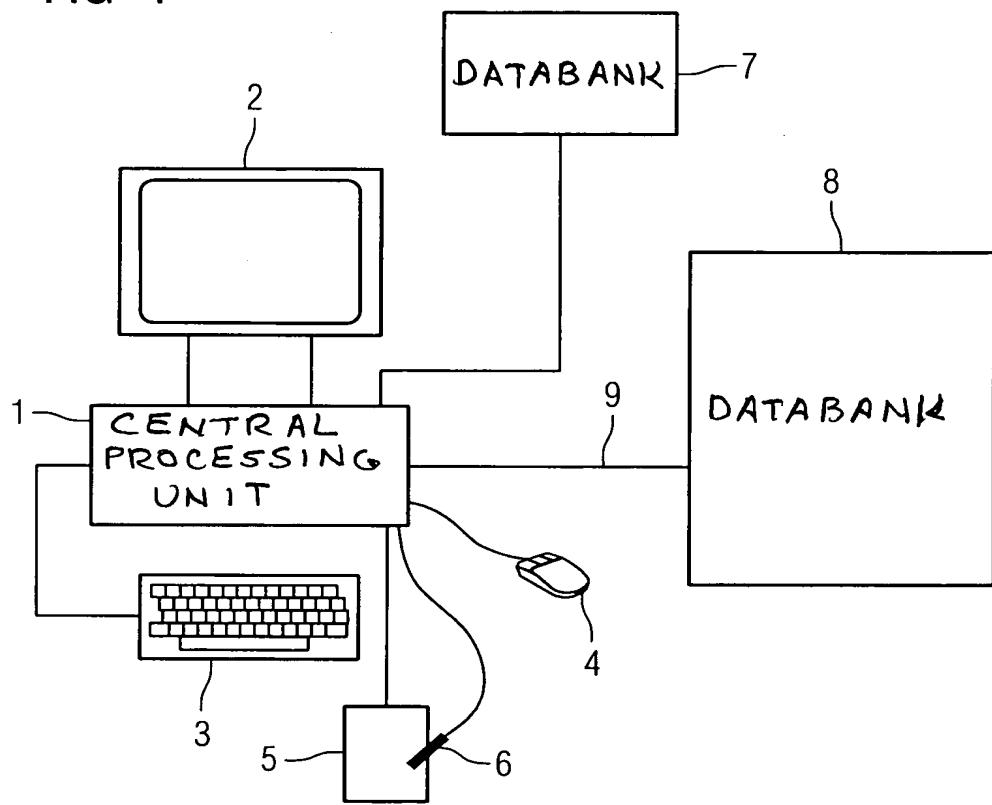

FIG 2



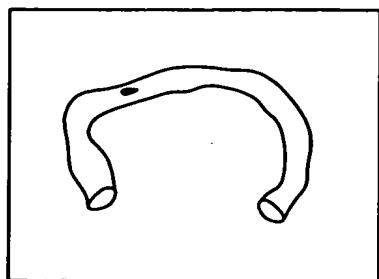

Considered by the doctor

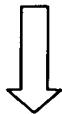

FIG 3



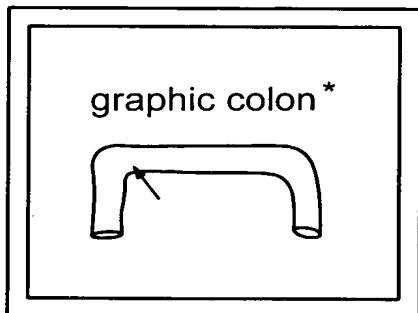

\* stored with all anatomical and pathophysiological information

MR lower intestine colon  
various expertise levels:

- experts
- specialist doctor
- assistant doctor
- beginner

FIG 4

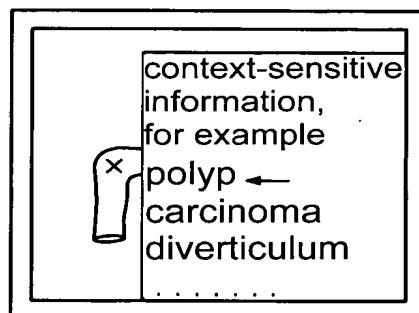

FIG 5

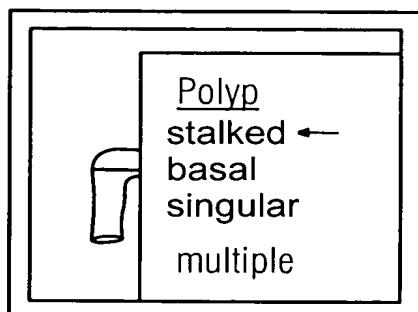

FIG 6

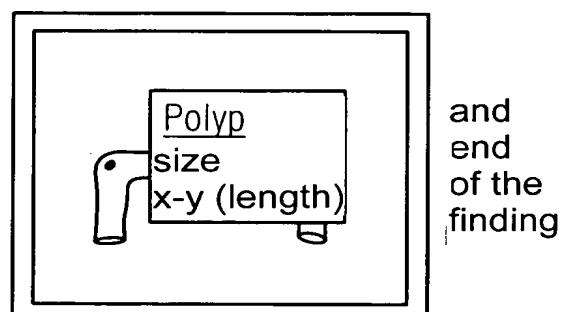

FIG 7



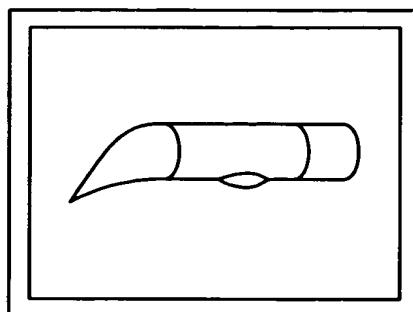

for example, liver diagnostic  
Gastro

FIG 8



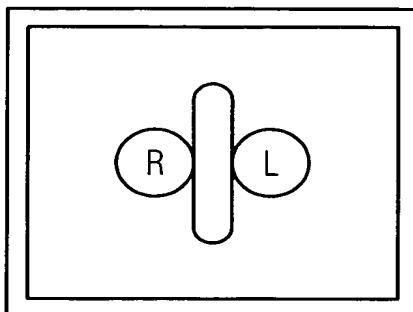

for example, thyroid diagnostic  
NUK

FIG 9



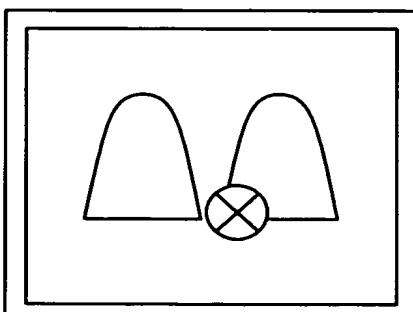

for example, lung diagnostic  
Cardiac

**FIG 10**